

Intratumoural Interleukin-2 Therapy Can Induce Regression of Non-resectable Mastocytoma in Dogs

PAUL G.P.M. ZIEKMAN^{1,2}, WILLEM DEN OTTER¹, JURGEN F.V. TAN^{1,3}, ERIK TESKE⁴,
JOLLE KIRPENSTEIJN⁴, JAN-WILLEM KOTEN¹ and JOHN J.L. JACOBS¹

¹Department of Urology, VU University Medical Centre, Amsterdam, the Netherlands;

²Veterinary Clinic Oisterwijk, the Netherlands;

³Veterinary Clinic De Korte Akkeren, Gouda, the Netherlands;

⁴Department of Clinical Sciences of Companion Animals, Utrecht University, Utrecht, the Netherlands

Abstract. Aim: Mast cell tumours (MCT) are common skin tumours in dogs. If complete surgical removal of the tumours is not possible, then another therapy is needed. In the current study we tested the therapeutic effect of intratumoural injection of interleukin-2 (IL-2). Materials and Methods: Seven dogs had non-resectable cutaneous MCT. The tumours were injected with 4.5×10^6 IU IL-2. Results: The early clinical effects in the seven dogs with cutaneous MCT were: complete regression (CR) in two dogs; partial regression (PR) in four, and stable disease (SD) in one dog. The final clinical effects were CR in three dogs, PR in two dogs, and PD in two dogs. Conclusion: This pilot study shows that intratumoural IL-2 application can exert an anti-MCT effect. A larger study would be required to precisely establish the magnitude of the therapeutic effect against MCT. A single application of IL-2 in cases of non-resectable MCT has no observable side-effects.

Mastocytomas (MCT) are common tumours of the skin in dogs (1). MCTs represent 6% of all tumours in the dog and 13% of all skin tumours in the dog (2). The mean age of dogs with cutaneous MCT is approximately 9 years. The biological behaviour of MCTs is variable; some dogs have solitary tumours, while others have multiple tumours (3). Surgical removal of MCTs is the treatment of choice. Wide margins (2 to 3 cm) are required because of the tendency of the tumour cells to spread around the tumour (4, 5). If complete removal with margins is not possible due to the

size or location, additional treatment such as radiotherapy or chemotherapy may be necessary (6, 7).

IL-2 is a cytokine that has antitumour effects when given systemically to human patients (8, 9, 10). The disadvantage of systemic IL-2 therapy is that the therapeutic effect is limited to about 20% objective responses in patients with metastasized renal cell carcinoma and metastasized melanoma (9). In addition, systemically-applied IL-2 causes severe side effects due to the generalized vascular leakage syndrome (9, 11, 12).

Local IL-2 application (intratumoural, peritumoural, intravesical) is far more effective than systemic IL-2 therapy. Locally-applied IL-2 causes hardly any side-effects (13-18). Our group is specialised in cancer treatment by local application of IL-2 (16). We have obtained good therapeutic effects against cancer in veterinary patients such as bovine ocular squamous cell carcinoma (19-21), bovine vulval papilloma and carcinoma complex (22, 23) and sarcoids in horses (24). In human patients, we have shown that local IL-2 application is therapeutically-effective against superficial bladder carcinoma (25) and nasopharyngeal carcinoma (15). The groups of Radny (14) and Pfohler (26) showed the effect of local IL-2 application on melanoma. IL-2 is also effective in a variety of other cancer types (10, 16).

Local injection of IL-2 leads to extravasation of fluid and erythrocytes at the injection site (11, 12, 27). This causes stagnation of the blood flow, leading to tumour cell death. At a later stage, leucocytes migrate to the dead tumour cells; this stimulates the immune response (16, 28, 29). In this article we describe a pilot study on the therapeutic effects of intratumoural application of IL-2 in dogs with non-resectable MCT.

Materials and Methods

Dogs with cutaneous MCTs were presented at our clinics in Oisterwijk and in Gouda. Inclusion criteria for this study were: (a) Cytologically-confirmed MCT that was thought to be non-resectable; tumours were regarded to be non-resectable when surgery required

This article is freely accessible online.

Correspondence to: Willem Den Otter, Department of Urology of VU Medical Centre, De Boelelaan 1117, 1007MB, Amsterdam, the Netherlands. Tel: +31 334940486, e-mail: W.den.Otter@live.nl

Key Words: Mastocytoma, interleukin-2, local therapy, immunotherapy, dogs.

Table I. Dogs with cytologically-proven mast cell tumours.

No	Breed	Gender	Age (years)	Size (mm)	Metastases
D1	Mixed breed	F	11	65×35×2	N
D2	Bernese Mountain dog	M	7	32×38×32	N
D3	Yorkshire terrier	F	14	22×30	N
D4	Jack russell terrier	F	7	20×12	N
D5	Rottweiler	MN	5	12×16	N
D6	Bouvier des flandres	F	6	10×10	N
D7	Golden Retriever	M	11.5	28×28	N
M1	Boxer	F	7	60×60	Y
M2	Labrador retriever	FN	10.5	50×50×20	Y
M3	Bernese Mountain dog	M	3.5	35×35	Y

No, Patient number; D, dog with skin tumour; M, dog with metastasis; F, female; M, male; N, neutered; Initial tumour size in mm in 2 or 3 dimensions (it is not always possible to measure tumour sizes in 3 dimensions). N, no; Y, yes.

amputation that was not acceptable to the owner. Animals with metastasis were accepted. (b) Clinical performance 0 (no clinical signs) to 3 (some tiredness and dyspnea). Exclusion criteria were: (a) Dogs that were thought to have surgically-resectable MCT. (b) The presence of other types of tumor. (c) Clinical performance 4 or 5 (poor condition: not able to care for themselves or close to death). (d) Previous treatments. All patients presented to our clinics fulfilling these criteria were included. The WHO or Zubrod clinical performance scale was used (30). Staging of the MCT was not performed as the group of 10 dogs was regarded to be too small for statistical analysis of subgroups. Urine analysis was not performed. H1/H2 antagonists were not needed and were not used. We performed an abdominal ultrasound search for metastases, especially in the liver and the spleen. Metastasis was confirmed cytologically.

Tumours in 10 dogs were unresectable and these were treated with intratumoural IL-2 therapy only. Three of these dogs had metastases: two of them had metastasis in the regional lymph node and one had a local metastasis (new tumour around the primary tumour) in the skin. The animals received one injection of 4.5×10^6 units of human recombinant IL-2 (Proleukin®, Novartis, Arnhem) in 0.25 ml solution in the primary tumour. This dose and the volume of the suspension were based on results described by Den Otter *et al.* (16). Only one injection of IL-2 was given, as experience has shown that one dose is usually effective (16). An exception was described by Kusnierczyk and others (31), but in their study in mice, additional IL-2 injections were given when the tumour started to re-grow; of course we could not do this for logistic reasons. Patients with a primary skin tumour and metastasis were included because in several studies it was shown that treatment of the primary tumour with IL-2 could lead to the regression of a metastasis (13, 29, 32).

Dogs were examined every month. Special attention was paid to the tumour size and the regional lymph nodes. Therapeutic effects are expressed as complete regression (CR): no tumour visible, partial regression (PR): tumour size less than 50% of the original tumour, stable disease (SD): tumour size 50-150% of the original tumour, and progressive disease (PD): tumour size more than 150% of the original tumour or tumour growth leading to death. Dogs were euthanized when they were too ill. We distinguished early and final clinical effects. Early effects are effects measured during the

Table II. Location of the skin tumours

No	Location
D1	Distal left fore limb
D2	Large foot pad of right fore limb
D3	Caudal knee of left hind limb
D4	Planum nasale
D5	Lateral of the preputium
D6	Planum nasale
D7	Large foot pad of right fore limb
M1	Distal right hind leg
M2	Ventral vulva and caudal skin abdomen
M3	Distal left hind limb

See Table I for dog identity.

Table III. Therapeutic results of intratumoural IL-2 therapy.

No	Early clinical effect ^a			Final clinical effect ^b		
	From ^c	To ^d	Effect	At ^e	Effect	TRD
D1	1	24	PR	29	PR	N
D2	7	7	PR	8	PR	TOP
D3	7	10	PR	10	CR	N
D4	1	2	SD	5	PD	Y
D5	3	21	CR	21	CR	N
D6	4	5	CR	6	PD	TRD
D7	2	4	PR	16	CR	N
M1	7	10	SD	18	PD	Y
M2	1	1	SD	2	PD	Y
M3	1	5	PD	35	PD	Y

^aEarly change in tumour growth after local IL-2 therapy; ^bClinical effect at last visit; ^cTime point in months after therapy that the early effect is visible; ^dLast time point that the early effect was observed; ^eTime point of final clinical effect; CR, complete regression (no tumour visible); PR, partial regression (tumour size <50% of the original tumour); SD, stable disease (tumour size 50-150% of the original tumour); PD, progressive disease (tumour size >150% of the original tumour); TRD, tumour-related death; TOP, taken of protocol; N, no; Y, yes.

first seven months after treatment. Final clinical effects are effects at the last visit of the living animal (before death due to cancer or other causes, or due to exclusion from further analysis).

Ethics. This research was performed in compliance with the guidelines of the Department of Clinical Sciences of Companion Animals, Utrecht. Written informed consent to treat the animals was given by the owners of the dogs.

Results

Ten dogs with non-resectable MCTs were treated with IL-2 injections into the primary tumour. Tables I and II present information about these dogs and their tumours. The age of

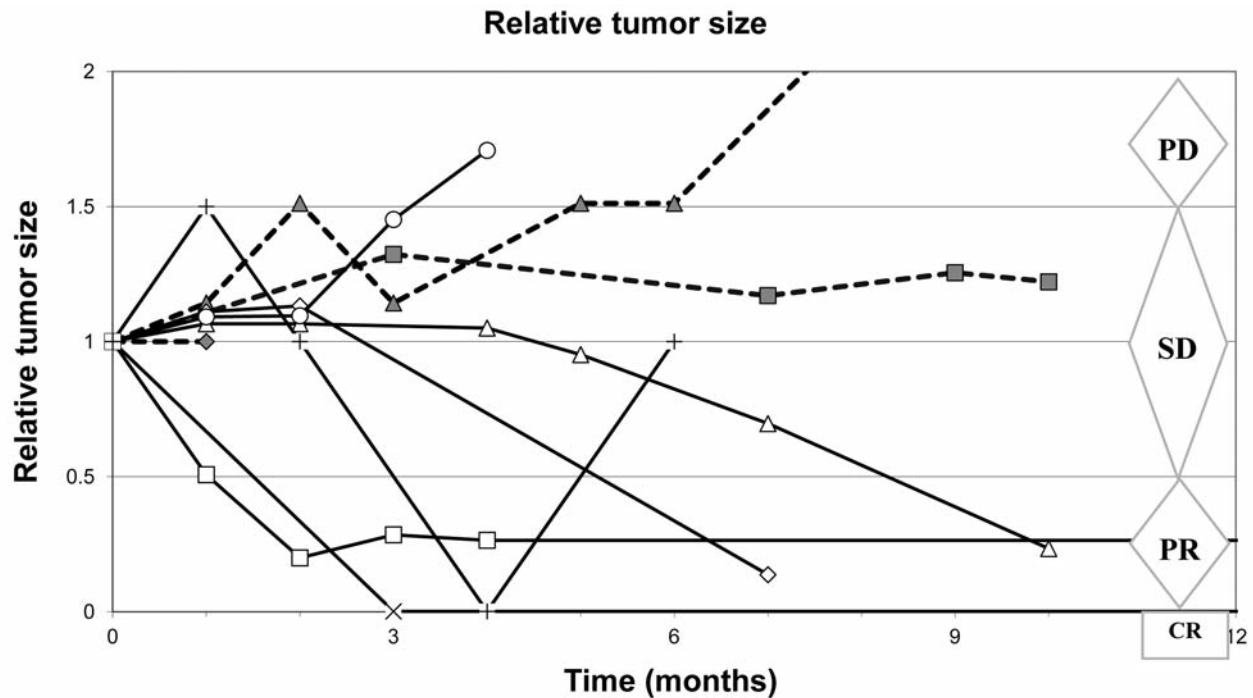

Figure 1. Growth kinetics of skin tumours after local IL-2 therapy-only. Closed symbols are data from animals with metastases. Open symbols are data from animals without metastases; Six out of seven cases of primary tumours without metastases regressed. Skin tumours with metastases tended to grow. Tumour regression is often a slow process, requiring more than 6 months.

the dogs was 3.5 to 14 years, with a mean of 8.8 years. The longest diameter of the tumours ranged from 10 to 65 mm (median=32 mm).

We did not observe any side-effects of local IL-2 treatment of MCT; thus no supplementary medication was required.

Non-metastasized tumours. Seven dogs had locally advanced tumours only (D1–D7; Tables I and II). Therapeutic effects are shown in Table III and Figure 1. Local treatment of mastocytomas D1–D7 led to clear early clinical effects: 2 CRs, 4 PRs, and 1 SD. The CRs lasted for 21 months (D5) and 6 months (D6). The final clinical effect observed at 5–29 months after treatment was 3 CRs, 2 PRs, and 2 PD. Consequently, in 5/7 animals there was a worthwhile clinical effect. Figure 1 shows that tumour regression induced by intratumoural IL-2 may be a slow process; regression of 4/5 tumours required more than 6 months. In one of the dogs with a PR (D2), the tumour became surgically removable. Therefore this dog was excluded from further analysis.

Metastasized tumours. Dog M1 had a metastasis in the regional lymph node. The primary tumour showed SD from 7 months to 10 months after treatment. Thereafter tumour growth progressed leading to death of the dog.

Dog M2 had a skin metastasis near the primary tumour. This dog died 2 months after treatment due to the tumour, without noticeable change of the size of the primary tumour, but the metastasis was growing.

Dog M3 had a metastasis in the regional lymph node. The primary tumour did not change in size after IL-2 treatment of the primary tumour up to 5 months after treatment. Only after 35 months' tumour progression did this dog die from MCT.

In dogs M1–M3 their metastases did not regress after IL-2 application to the primary tumour.

Figure 1 shows the different therapeutic effects in animals with non-metastasized skin tumours and those with primary tumours with a metastasis: those with non-metastasized tumours usually showed a therapeutic effect (CR, PR, SD), whereas the primary tumours with a metastasis did not regress.

Discussion

In this article we describe local (intratumoural) IL-2 application for non-resectable MCT in dogs. The therapeutic effect against inoperable, non-metastasized MCT is convincing: two dogs (numbers D5 and D6) had a CR. In D5, this lasted for at least 21 months. Three dogs (D1–D3) had a PR with a 4- to 7-fold decrease in tumour size. The

tumour in dog 2 regressed sufficiently for surgery to be undertaken. A longer follow-up might have resulted in even better results, as the tumour response to IL-2 is often slow. Such a slow regression has also been reported in cattle with ocular squamous cell carcinoma treated with local IL-2 therapy (19-21). Slow tumour regression is also the case in MCT, as illustrated in Figure 1, where the regression of tumours of four dogs required more than six months.

In the three dogs with metastasized MCTs no therapeutic effects were obtained, as early effects comprised of two SDs and one PD, and the final clinical effects were three PDs. The lack of effect on the non-treated metastases was rather surprising as in other models there were therapeutic effects on non-treated tumours at a distant site. This occurred with transplanted SL2 lymphoma in mice (13, 29, 32), transplanted carcinoma in the ears of rabbits (33) and bovine vulval papilloma and carcinoma complex (22).

We explain the mechanism of local IL-2 activity as follows: IL-2 induces vascular leakage leading to oedema. This inhibits the circulation of fluid, causing lack of oxygen and nutrients for the tumour cells. Many of these tumour cells die. The tumour debris is phagocytosed and this leads to immunity (16). This immune process and in particular the phagocytic process, requires time. This explains why tumour regression requires months.

Local IL-2 treatment of MCT in dogs is easy. We did not observe any side-effect of local IL-2 treatment of MCT (erythema, necrosis, pain, gastrointestinal effects, *etc.*). Den Otter *et al.* (16) reviewed the toxic effects of local IL-2 application to human patients with cancer. There were 24 articles with an abstract mentioning toxic side-effects. In 20, there were no or only minor side effects reported, one reported some side-effects (1/9 patients had fever grade I and 7/9 patients had hypotension grade I-II) and 3 mentioned more serious side-effects. The latter three studies used very high doses for intrapleural, intraperitoneal or subcutaneous administration. Hence, side effects are mainly expected after very high doses of IL-2, but not after the relatively low doses that we applied locally. Such massive doses act in a pseudo-systemic manner. Much of the IL-2 is absorbed and as a consequence will give generalised effects similar to systemic treatment.

Usually it is not necessary to sedate the animal. Only a single treatment is sufficient in most cases (16, 33). A clear exception was the treatment of transplanted MC38 colon carcinoma in mice, where multiple IL-2 treatments led to better therapeutical effects than did a single treatment (31).

The results described here warrant further studies on local IL-2 application for MCT in dogs. These studies should comprise of more animals than we included, compare therapeutic effects after single and multiple local IL-2 applications, and should use stratification to allow for comparison of the therapeutic effects on MCTs with different grades of malignancy. The effects on non-treated metastases also requires further study.

Conclusion

A single application of IL-2 for non-resectable MCT is feasible, has no observable side-effects, does not require invasive surgery, does not need frequent irradiation sessions with sedation, does not need multiple toxic chemotherapy, and is cheap. This study shows convincingly that local IL-2 application can exert a therapeutic effect against MCT. The results warrant a larger study with more patients to establish the anti-MCT effect more precisely.

Conflicts of Interest

None of the Authors of this article has financial or personal relationship with other people or organisations that could inappropriately influence or bias the content of the article.

Acknowledgements

We acknowledge receiving a grant of the Stichting Nationaal Fonds tegen Kanker (SNFK), Amsterdam, to JLLJ

References

- Priester WA: Skin tumors in domestic animals. Data from 12 United States and Canada colleges of veterinary medicine. *J Nat Cancer Inst* 50: 457-466, 1973.
- Orkin M and Schwarzman RM: Comparative study of canine and human dermatology. II. Cutaneous tumors: The mast cell and canine mastocytoma. *J Investigative Dermatol* 32: 451-466, 1959.
- Vail DM: Mast cell tumors. *In: Small Animal Clinical Oncology; Withrow SJ and EG MacEwen EG (eds.). W.B. Saunders, London, p. 192, 1989.*
- Murphy S: Mast cell tumours. *In: BSAVA Manual of Canine and Feline Oncology. Dobson J, Lascelles B and Duncan X (eds.). John Wiley & Sons, London, pp. 161-167, 2003.*
- Simpson AM, Ludwig LL, Newman SJ, Bergman PJ, Hottinger HA and Patnaik AK: Evaluation of surgical margins required for complete excision of cutaneous mast cell tumors in dogs. *J Vet Med Assoc* 224: 236-240, 2004.
- Bostock DE: The prognosis following surgical removal of mastocytomas in dogs. *J Small Anim Pract* 14: 27-41, 1973.
- Michels GM, Knapp DW, DeNicola DB, Glickman N and Bonney P: Prognosis following surgical excision of canine cutaneous mast cell tumors with histopathologically tumor-free *versus* nontumor-free margins. *J Am Anim Hosp Assoc* 38: 458-466, 2002.
- Rosenberg SA, Lotze MT, Muul LM, Leitman S, Chang AE, Ettinghausen SE, Matory YL, Skibber JM, Shiloni E and Vetto JT: Observations on the systemic administration of autologous lymphokine activated killer cells and recombinant IL-2 to patients with metastatic cancer. *New Engl J Med* 313: 1485-1492, 1985.
- Janssen RA, Mulder NH, The TH and De Leij L: The immunological effects of interleukin-2 *in vivo*. *Cancer Immunol Immunother* 39: 207-216, 1994.
- Grande C, Firvida JL, Navas V and Casal J: Interleukin-2 for the treatment of solid tumors other than melanoma and renal cell carcinoma. *Anticancer Drugs* 17: 1-12, 2006.

- 11 Rosenstein M, Ettinghausen SE and Rosenberg SA: Extravasation of extravascular fluid mediated by the systemic administration of recombinant interleukin 2. *J Immunol* 137: 1735-1742, 1986.
- 12 Baluna R and Vitetta E: Vascular leak syndrome: A side-effect of immunotherapy. *Immunopharmacol* 37: 117-132, 1997.
- 13 Maas RA, Dullens HFJ, De Jong WH and Den Otter W: Immunotherapy of mice with a large burden of disseminated lymphoma with low-dose interleukin-2. *Cancer Res* 49: 7037-7040, 1989.
- 14 Radny P, Caroli UM, Bauer J, Paul T, Schlegel C, Eigentler TK, Weide B, Schwartz M and Garbe C: Phase II trial of intralesional therapy with interleukin-2 in soft-tissue melanoma metastases. *Br J Cancer* 89: 1620-1626, 2003.
- 15 Jacobs JLL, Hordijk GJ, Jürgenliemk-Schulz IM, Terhaard CH, Koten JW, Battermann JJ and Den Otter W: Treatment of stage III-IV nasopharyngeal carcinomas by external beam irradiation and local low doses of IL-2. *Cancer Immunol Immunother* 54: 792-798, 2005.
- 16 Den Otter W, Jacobs JLL, Battermann JJ, Hordijk G, Krastev Z, Moiseeva EV, Stewart RJ, Ziekman, PGP, and Koten JW: Local therapy of cancer with free IL-2. *Cancer Immunol Immunother* 57: 931-950, 2008.
- 17 Shaker MA and Younes HM: Interleukin-2: Evaluation of routes of administration and current delivery systems in cancer therapy. *J Pharmacol Sciences* 98: 2268-2298: 2009.
- 18 Stewart RJ, Masztalerz A, Jacobs JJ and Den Otter W: Local interleukin-2 and interleukin-12 therapy of bovine ocular squamous cell carcinomas. *Vet Immunol Immunopathol* 106: 277-284, 2005.
- 19 Rutten VPMG, Klein WR, De Jong WA, Misdorp W, Den Otter W, Steerenberg PA, De Jong WH and Ruitenberg EJ: Local interleukin-2 therapy in bovine ocular squamous cell carcinoma. A pilot study. *Cancer Immunol Immunother* 30: 165-169, 1989.
- 20 Den Otter W, Hill FWG, Klein WR, Koten JW, Steerenberg PA, De Mulder PH, Rhode C, Stewart R, Faber JA, Ruitenberg EJ and Rutten VPMG: Therapy of bovine ocular squamous cell carcinoma with local doses of interleukin-2: 67% complete regression after 20 months of follow-up. *Cancer Immunol Immunother* 41: 10-14, 1995.
- 21 Stewart RJE, Hill FW, Masztalerz A, Jacobs JLL, Koten JW and Den Otter W: Treatment of ocular squamous cell carcinomas in cattle with interleukin-2. *Vet Rec* 159: 668-672, 2006.
- 22 Hill FWG, Klein WR, Hoyer HJ, Rutten VPMG, Kock N, Koten JW, Steerenberg PA, Ruitenberg EJ and Den Otter W: Antitumor effect of locally injected low doses of recombinant human interleukin-2 in bovine vulval papilloma and carcinoma. *Vet Immunol Immunopathol* 41: 19-29, 1994.
- 23 Stewart RJE, Jacobs JLL and Koten JW: Local interleukin-2 therapy of bovine vulval papilloma and carcinoma complex. *Vet Rec* 167: 825-826, 2010.
- 24 Spoormakers TJ, Klein WR, Jacobs JLL, Van Den Ingh TS, Koten JW and Den Otter W: Comparison of the efficacy of local treatment of equine sarcoids with IL-2 or cisplatin/IL-2. *Cancer Immunol Immunother* 52: 179-184, 2003.
- 25 Den Otter W, Dobrowolski Z, Bugajski A, Papla B, Van der Meijden, AP, Koten JW, Boon TA, Siedlar M and Zembala M: Intravesical IL-2 to treat T1 papillary carcinoma: Regression of marker lesions in 8 out of 10 patients. *J Urol* 159: 1183-1186, 1998.
- 26 Pfohler C, Steinhäuser S, Wagner A, Urugel S and Tilgen W: Complete remission of cutaneous satellite and in-transit metastases. After intralesional therapy with interleukin-2 in two patients with malignant melanoma (German). *Hautarzt* 55: 171-175, 2004.
- 27 Jacobs JLL, Sparendam D and Den Otter W: Local interleukin 2 therapy is most effective against cancer when injected intratumorally. *Cancer Immunol Immunother* 54: 647-654, 2005.
- 28 Maas RA, Roest PA, Becker M, Weimar IS, Dullens HFJ and Den Otter W: Effector cells of low-dose IL-2 immunotherapy in tumor bearing mice: Tumor cell killing by CD8⁺ cytotoxic T-lymphocytes and macrophages. *Immunobiol* 186: 214-223, 1992.
- 29 Maas RA, Van Weering DHJ, Dullens HFJ and Den Otter W: Intratumoral low-dose interleukin-2 induces rejection of distant solid tumour. *Cancer Immunol Immunother* 33: 389-394, 1991.
- 30 Oken MM, Creech RH, Tormey DC, Horton J, Davis TE, McFadden ET, Carbone PP: Toxicity and response criteria of the Eastern Cooperative Oncology Group. *Am J Clin Oncol* 5: 649-655, 1982.
- 31 Kusnierczyk, H, Pajtasz-Piasecka EE, Koten JW, Bijleveld C, Krawczyk K and Den Otter W: Further development of local IL-2 therapy of cancer: Multiple *versus* single IL-2 treatment of transplanted murine colon carcinoma. *Cancer Immunol Immunother* 53: 445-452, 2004.
- 32 Everse LA, Renes IB, Jürgenliemk-Schulz I.M, Rutgers DH, Bernsen MR, Dullens HFJ, Den Otter W and Battermann JJ: Local low-dose interleukin-2 induces systemic immunity when combined with radiotherapy of cancer. A pre-clinical study. *International J Cancer* 72: 1003-1007, 1997.
- 33 Van Es R, Baselmans AHC, Koten JW, Van Dijk JE, Koole R and Den Otter W: Perilesional treatment of a VX2 head and neck cancer model can induce a systemic anti-tumor activity. *Anticancer Res* 20: 4163-4170, 2000.
- 33 Den Otter W, Cadée J, Gavhumende R, De Groot CJ, Hennink WE and Stewart R: Effective cancer therapy with a single injection of interleukin-2 at the site of the tumor. *Cancer Immunol Immunother* 48: 419-420, 1999.

Received October 4, 2012

Revised November 23, 2012

Accepted November 26, 2012